Cardiología: ECG caso internos 2011



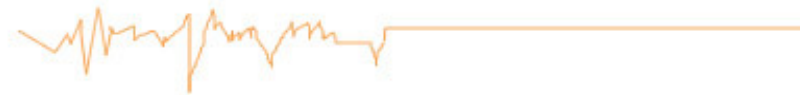

Dr. Alberto Estévez

■ 25/12/2010

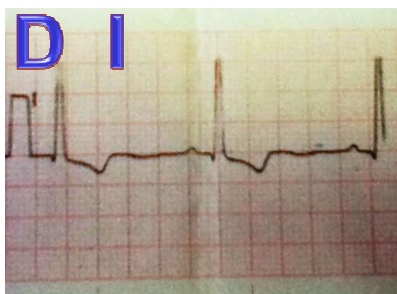

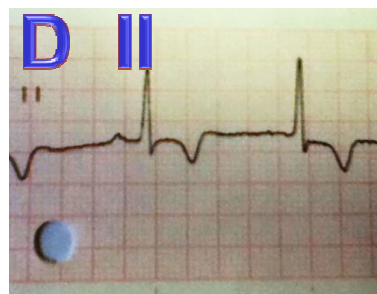

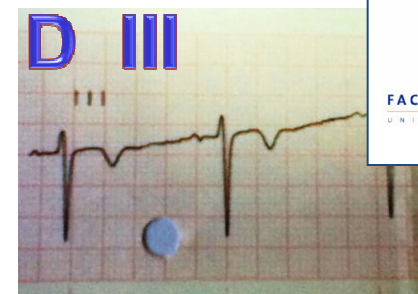

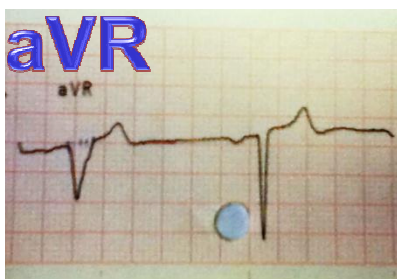

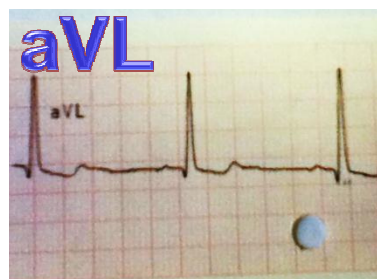

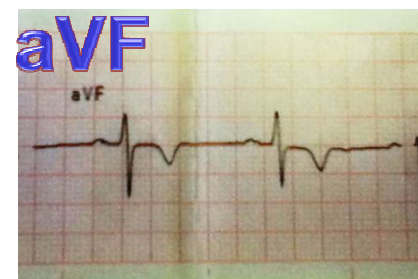

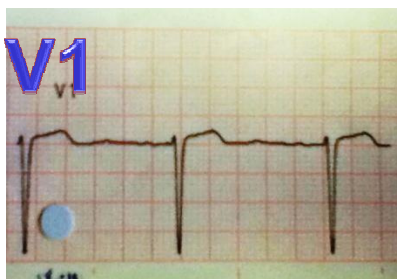

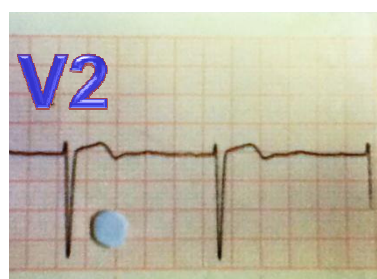

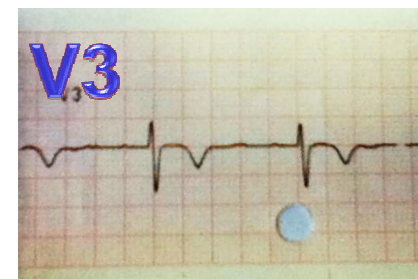

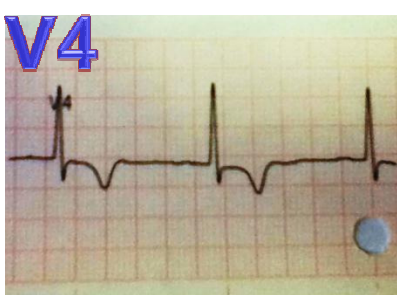

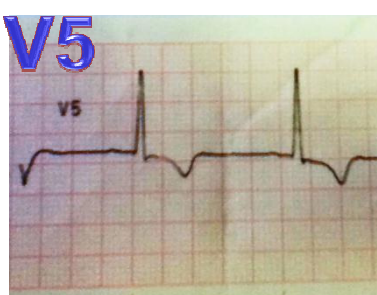

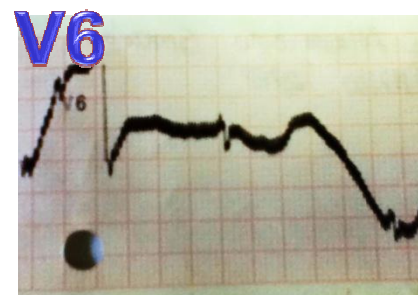

■ 13/02/2011

D I



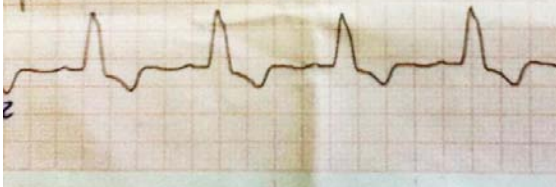

D II



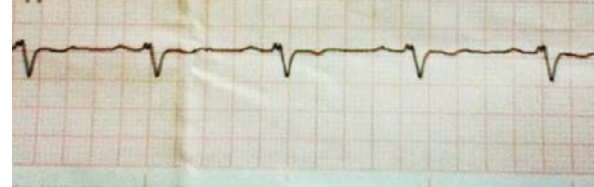

D III



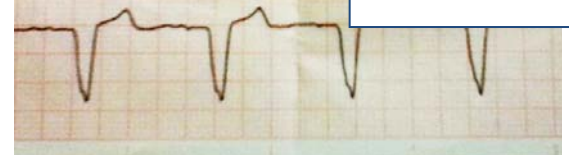

aVR



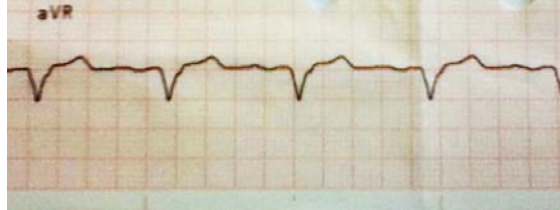

aVL



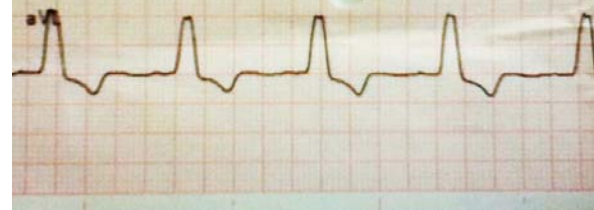

aVF



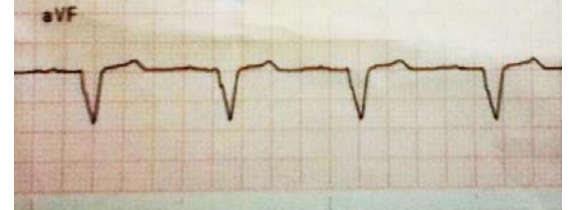

V1



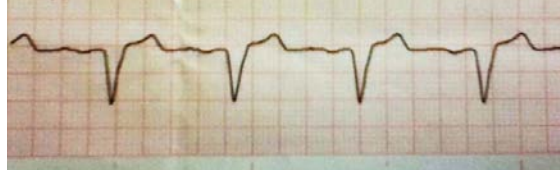

V2



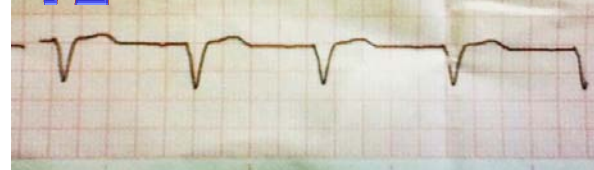

V3



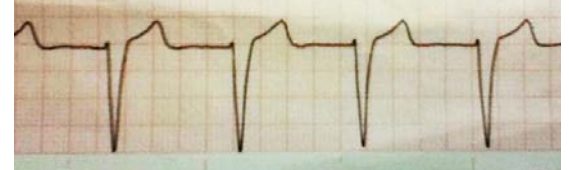

V4



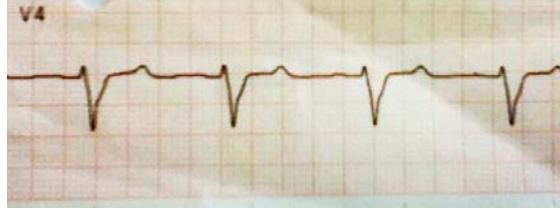

V5



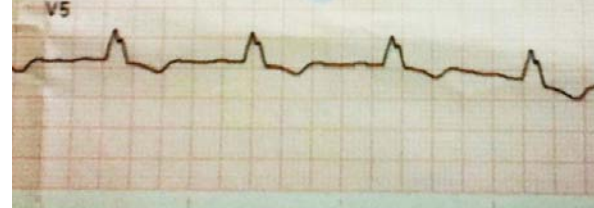

V6



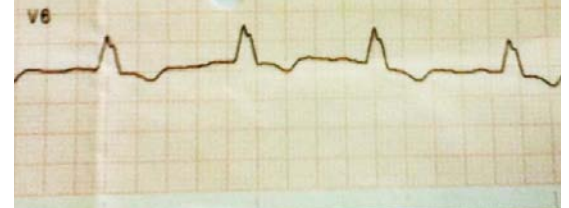

■ 18/02/2011



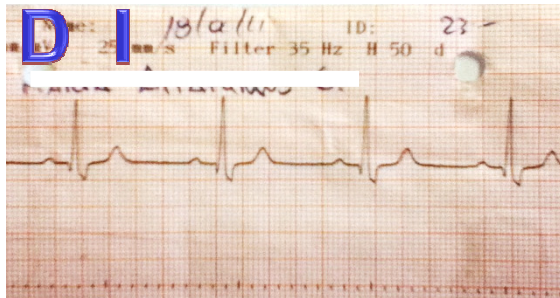

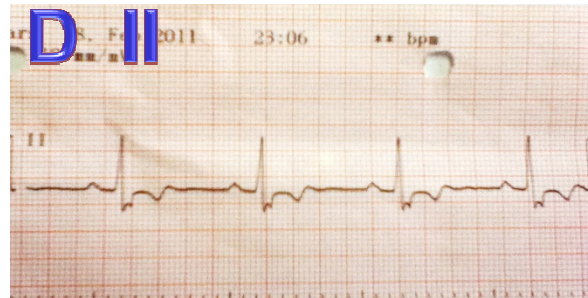

D III



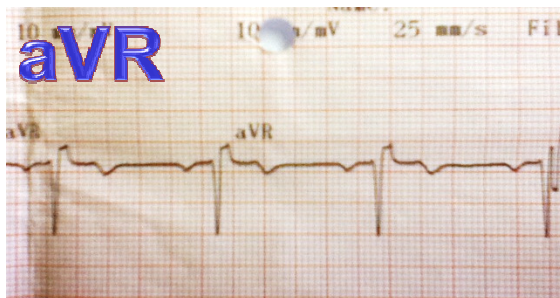

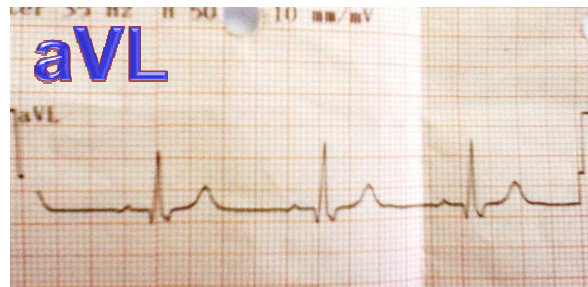

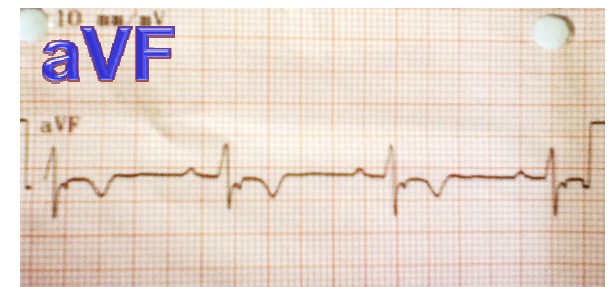

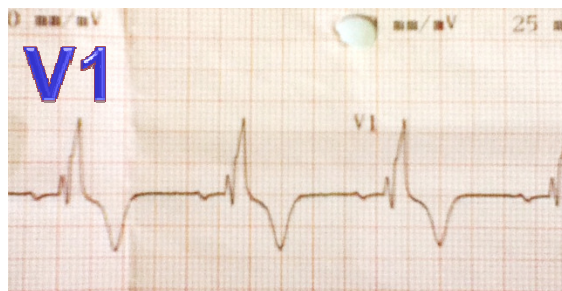

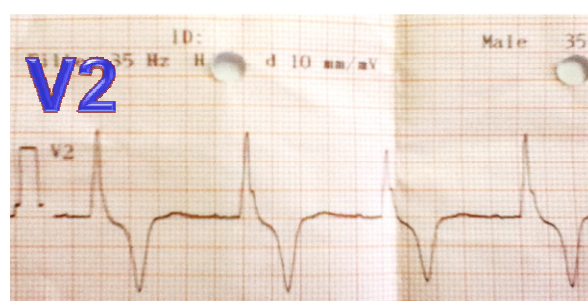

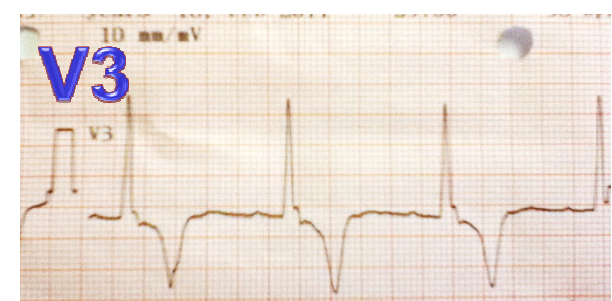

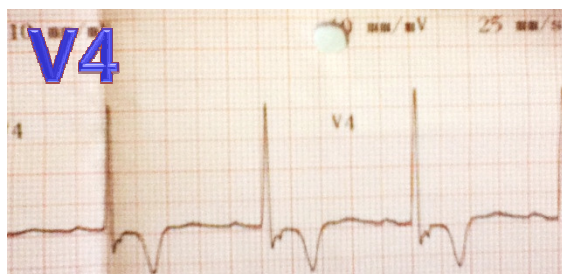

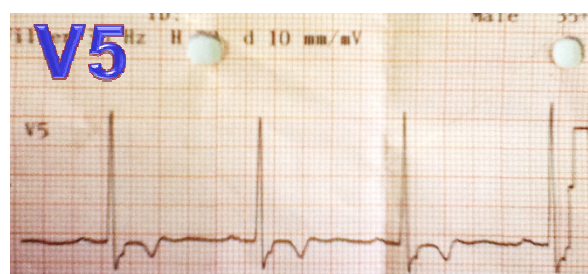

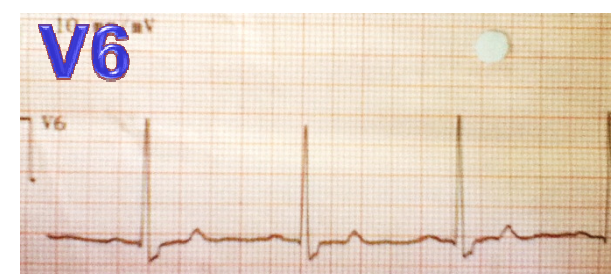

■ 21/02/2011 - 07:00 hrs



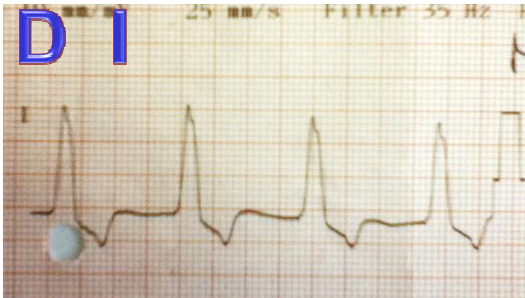

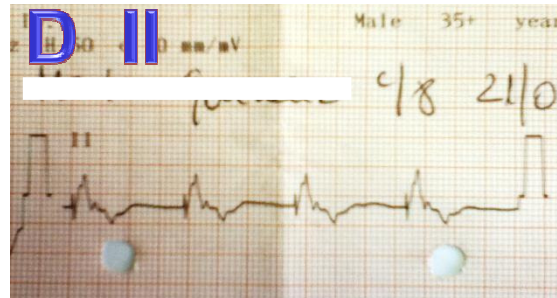

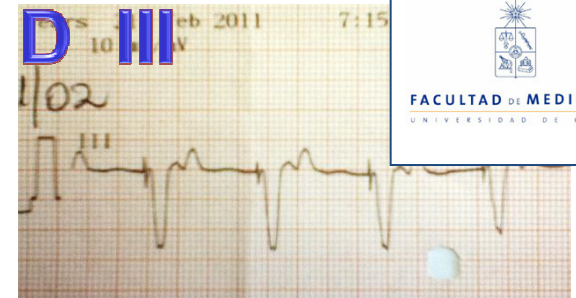

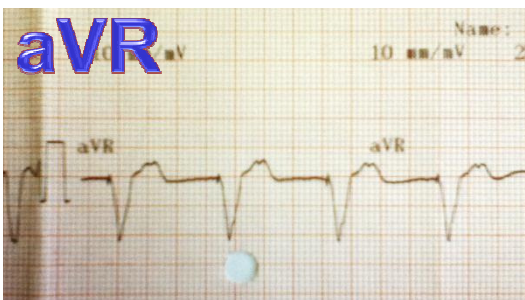

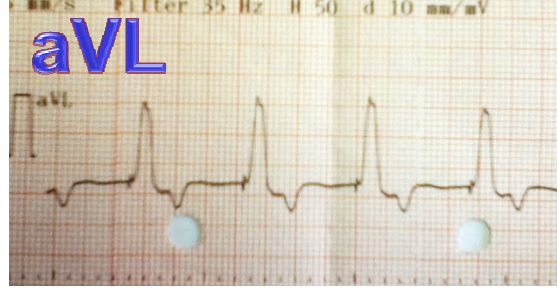

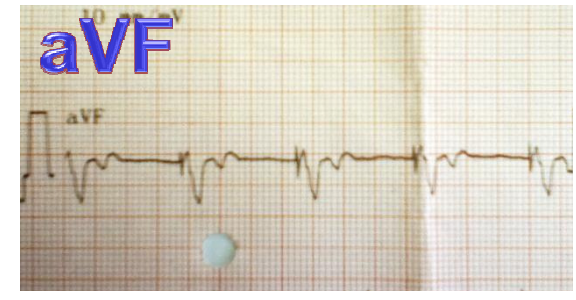

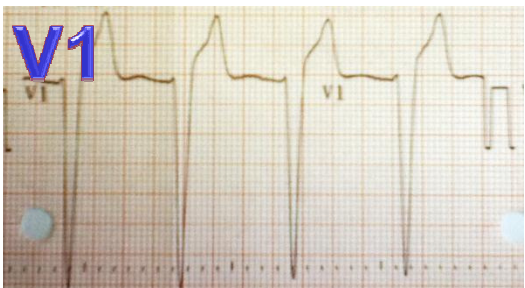

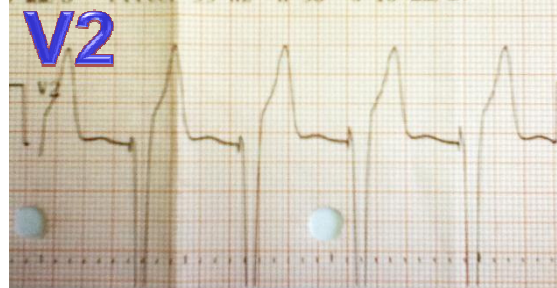

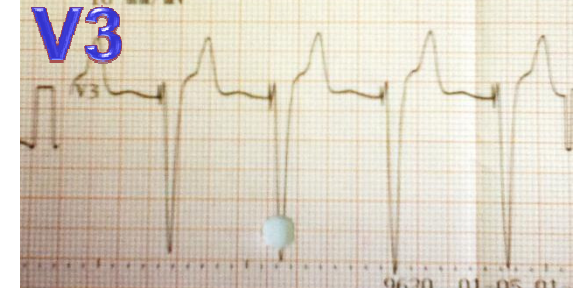

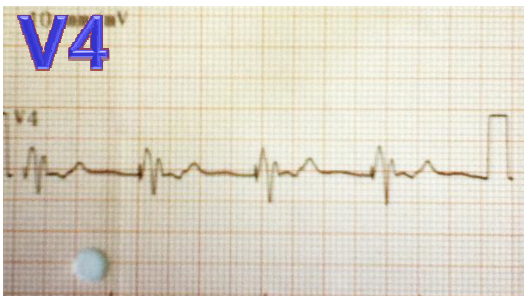

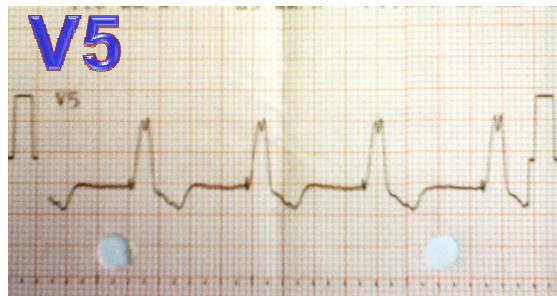

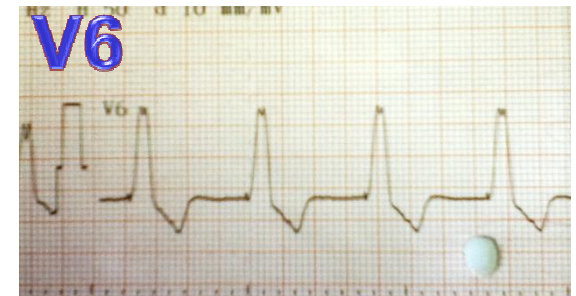

■ 21/02/2011 - 09:00 hrs



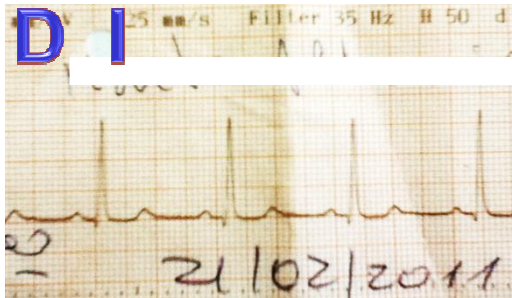

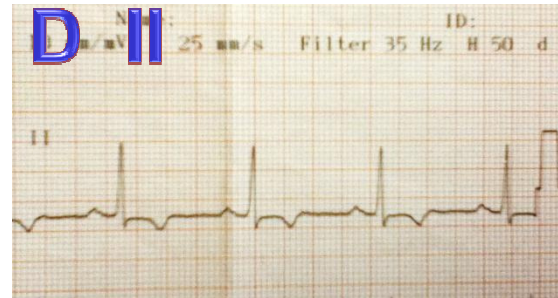

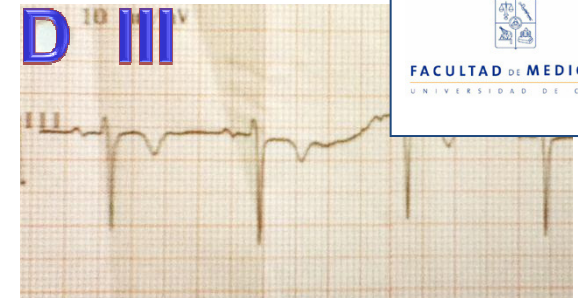

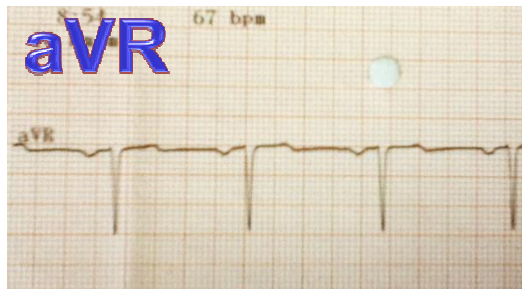

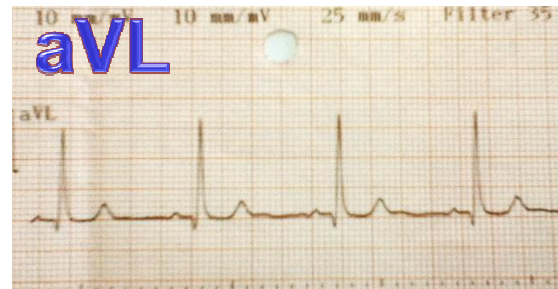

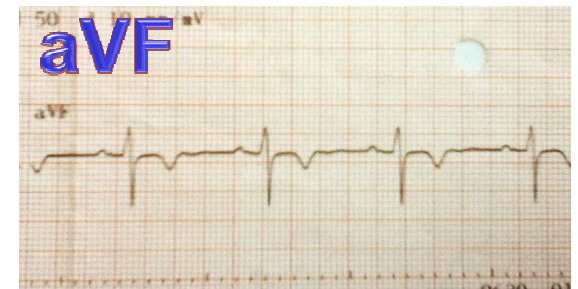

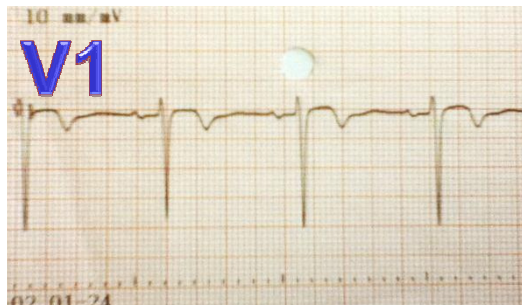

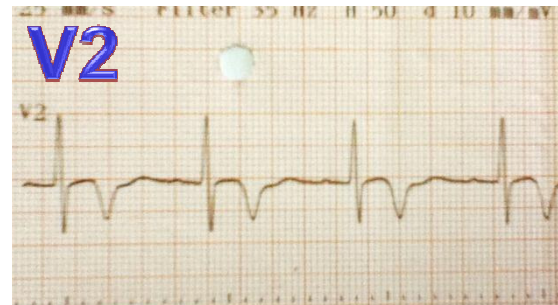

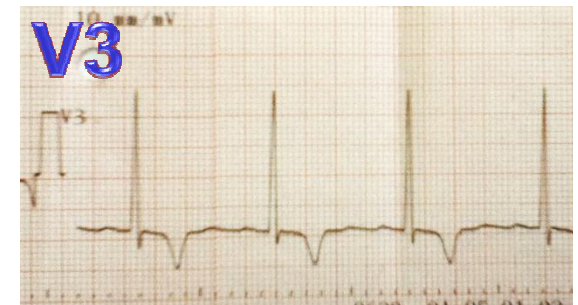

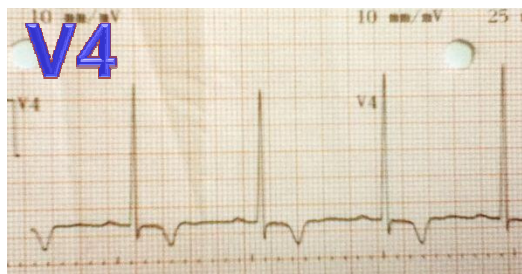

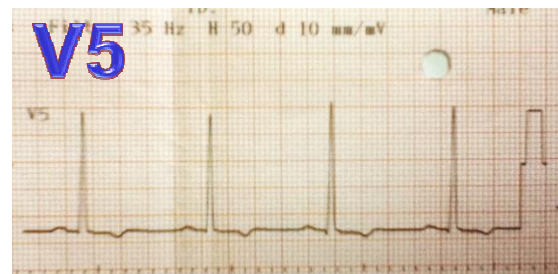

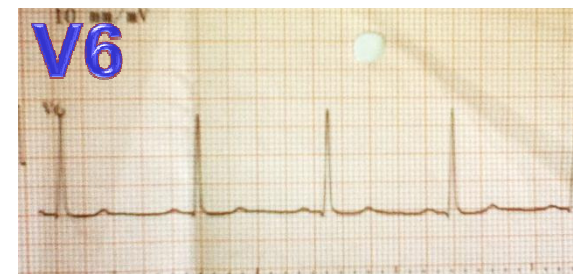

■ 22/02/2011



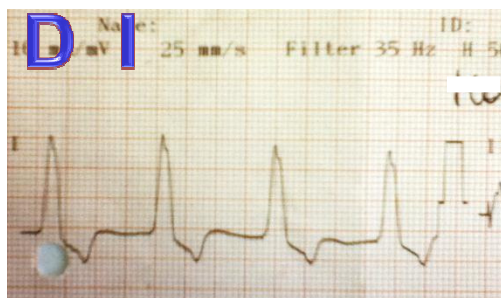

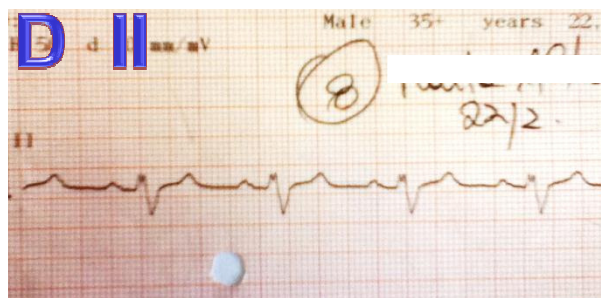

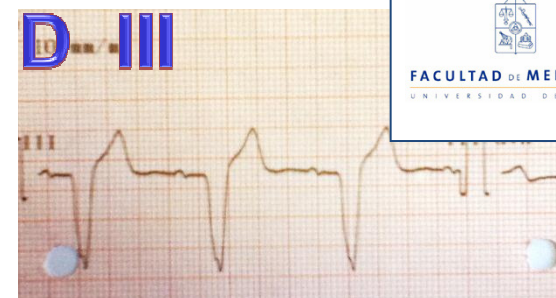

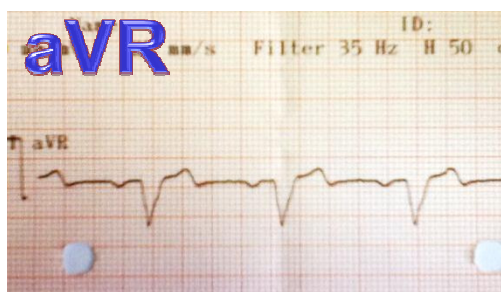

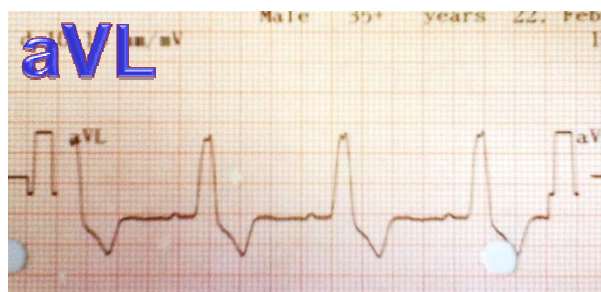

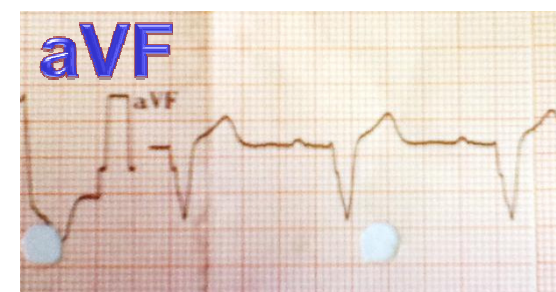

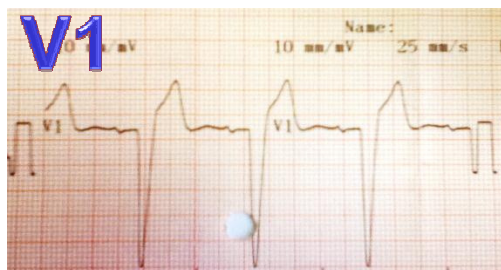

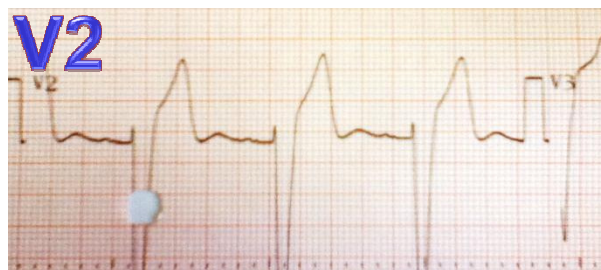

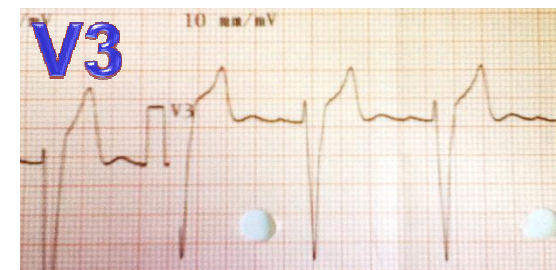

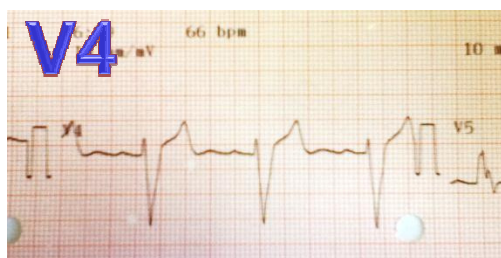

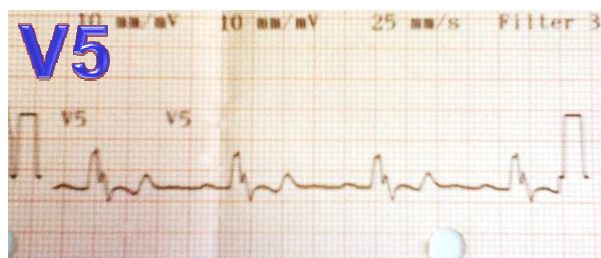

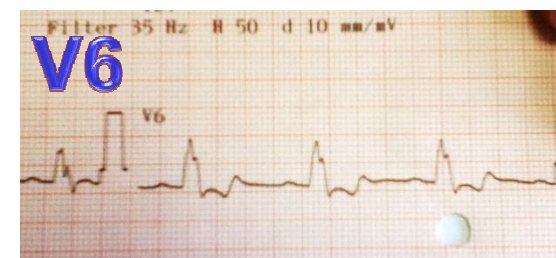

■ 23/02/2011



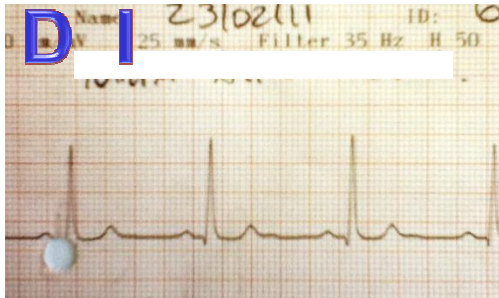

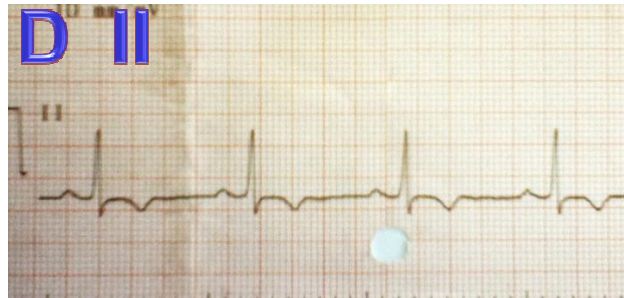

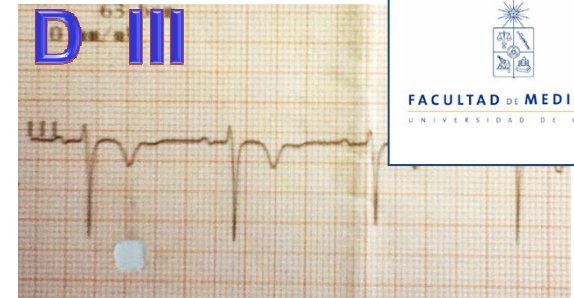

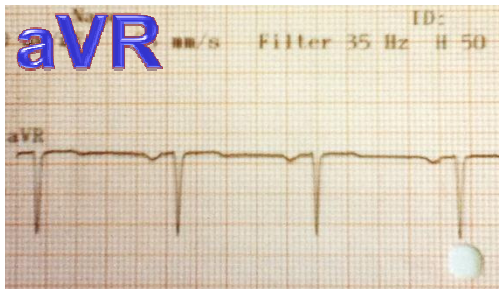

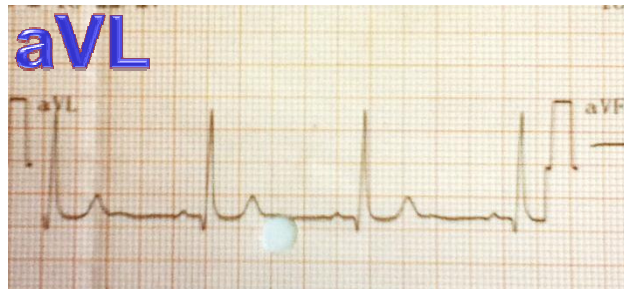

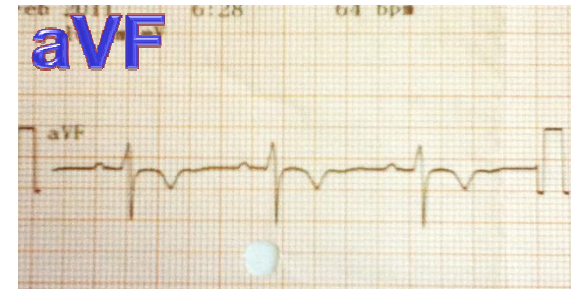

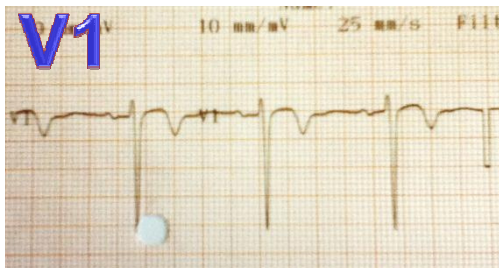

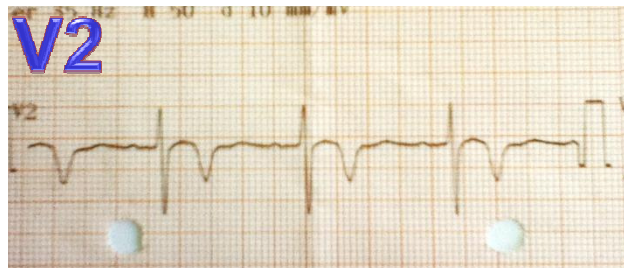

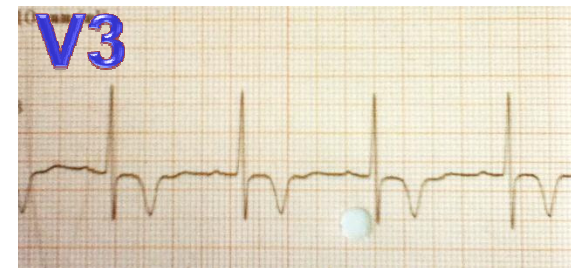

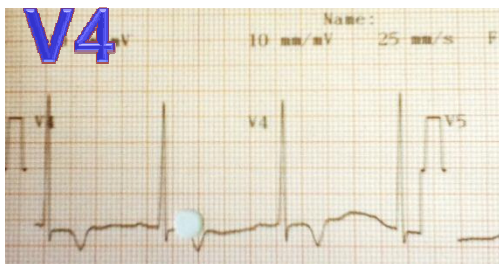

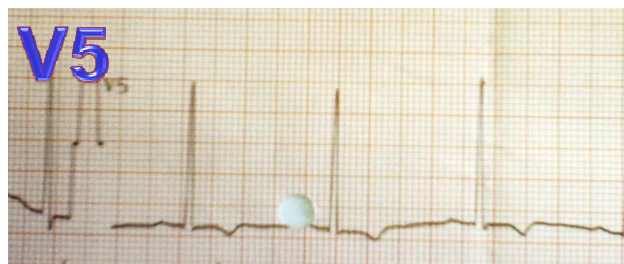

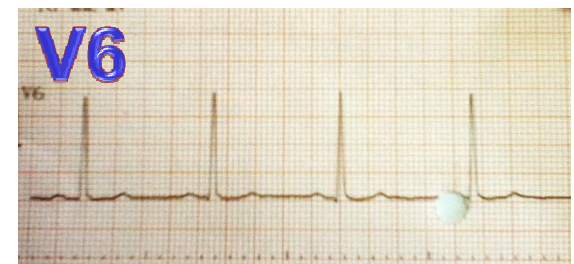

■ 24/02/2011



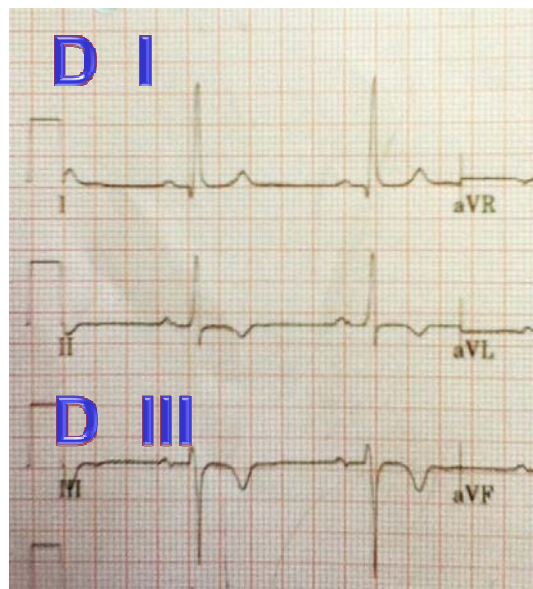

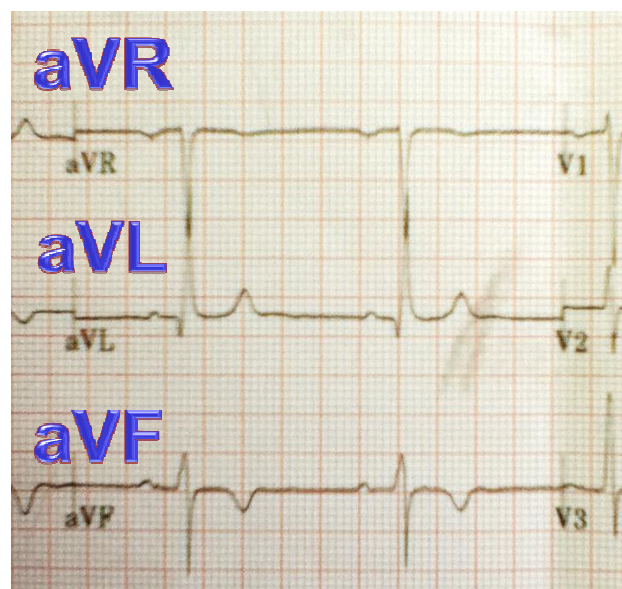

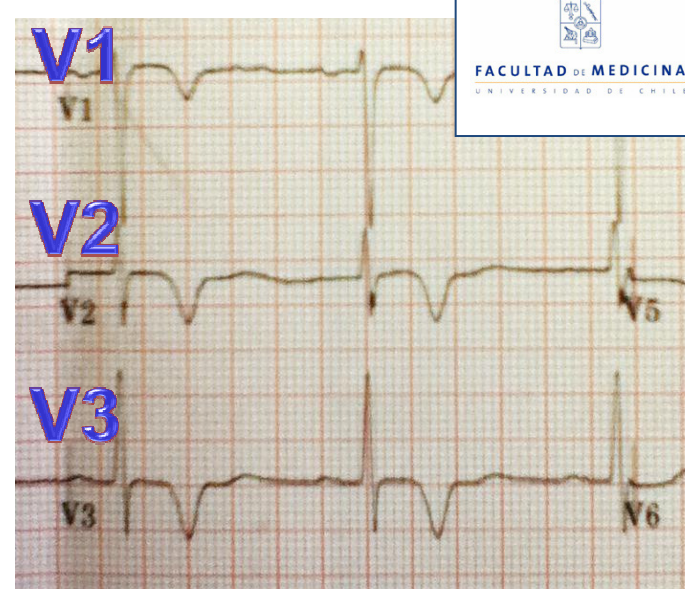

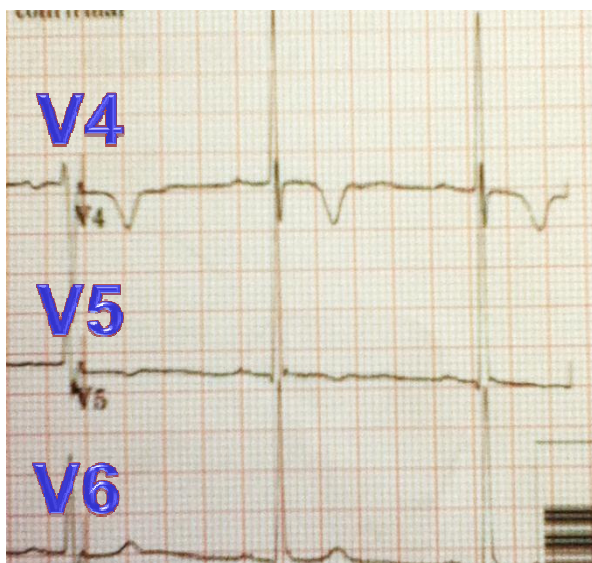

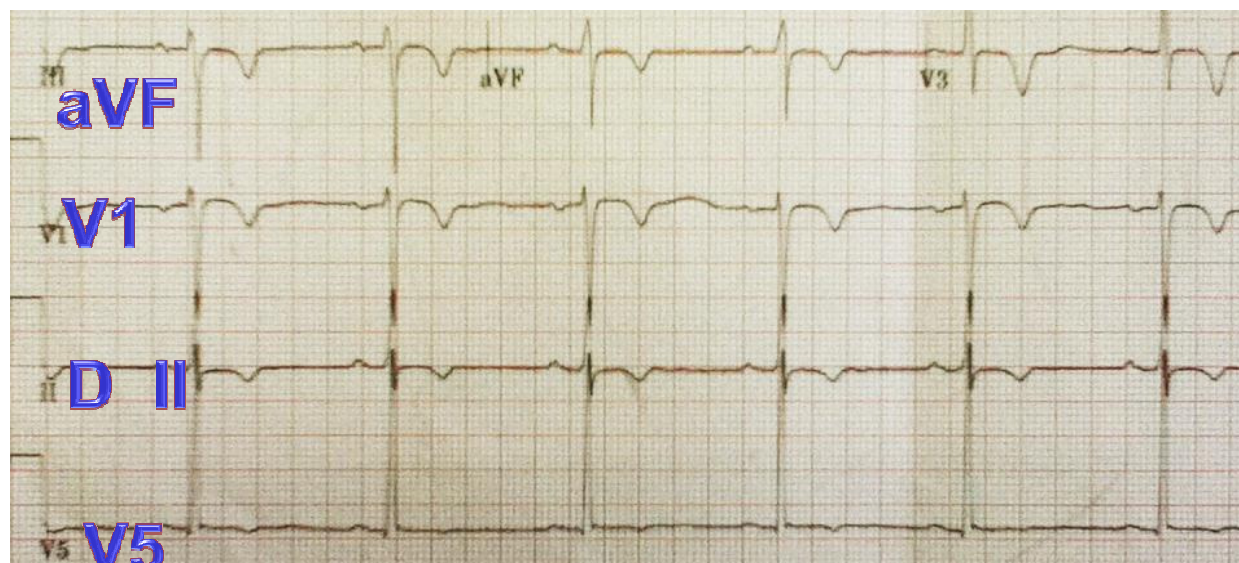

■ 25/02/2011

